

# ***Press-Book***

# ***Syndrome de Poland***



3D custom-made implants

***Type 1 : Plan sous cutané correct***

***Type 2 : Plan sous cutané plus atrophique***

***Type 3 : Atrophie du plan sous cutané avec déformation thoracique***

***Type 4 : Reprise des échecs de corrections antérieures (Lambeau grand dorsal, prothèses mammaires)***

*Type : 1*

*Homme*

*Avant*

*1 an après*



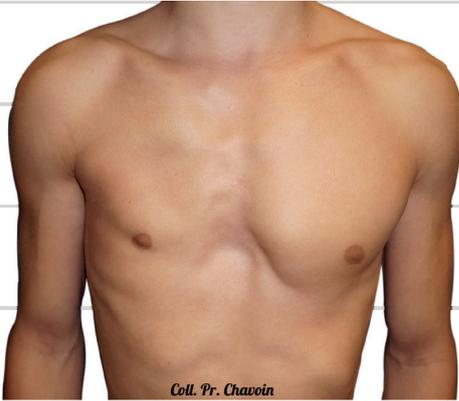

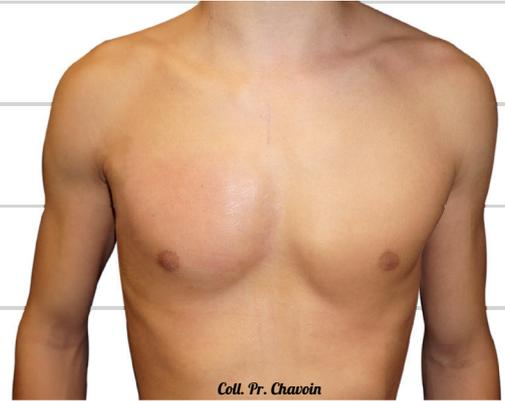

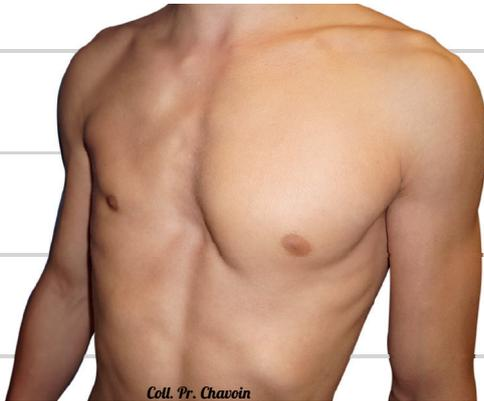

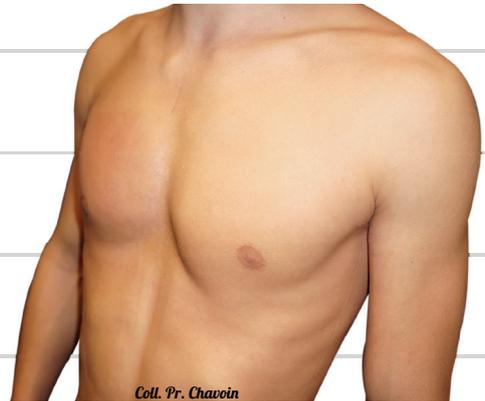

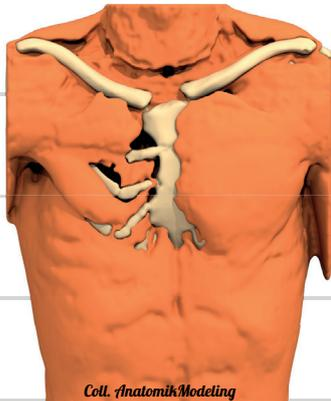

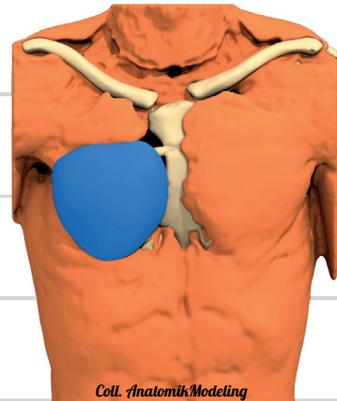

3D custom-made implants

*Type : 2*

*Homme*

*Avant*

*3 mois après*

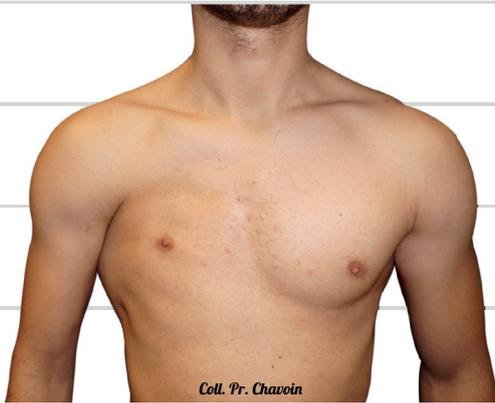

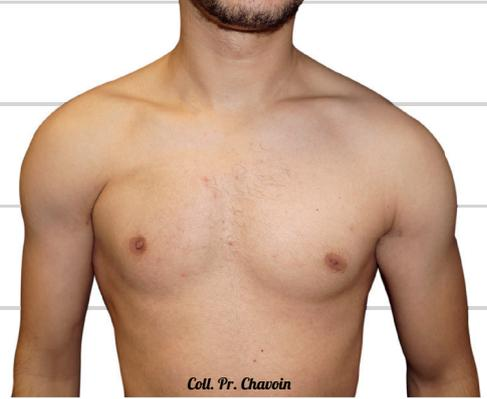

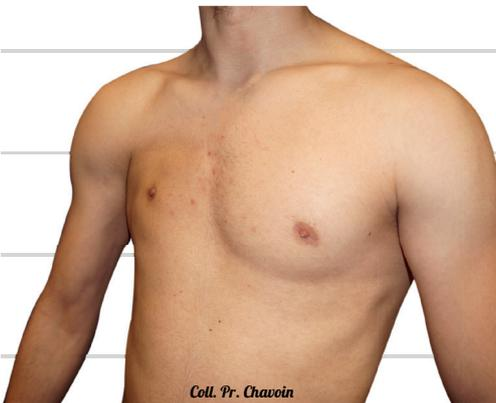

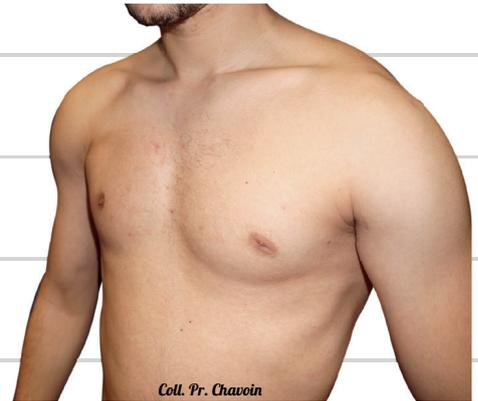

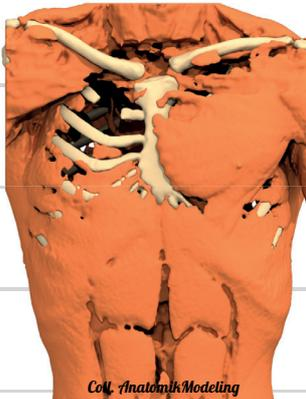

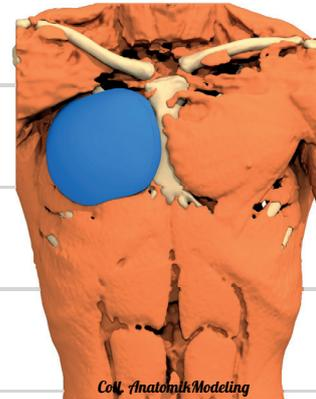

*Type : 3*

*Homme*

*Avant*

*3 mois après*

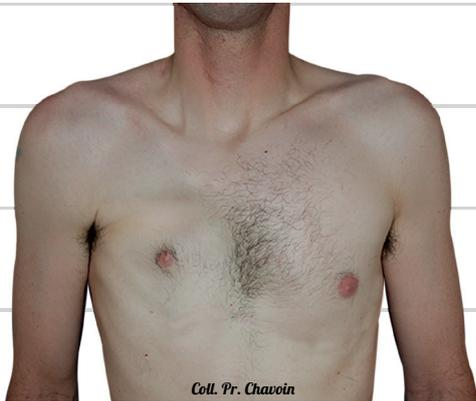

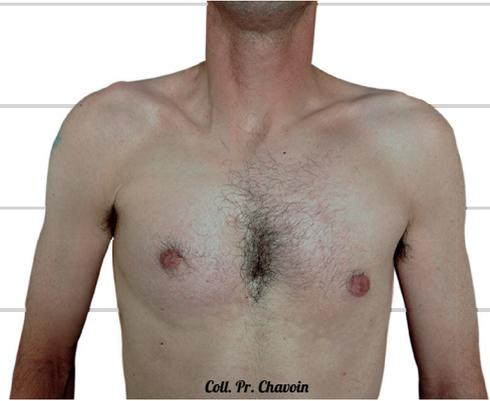

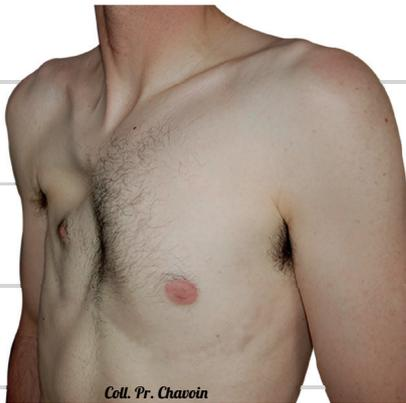

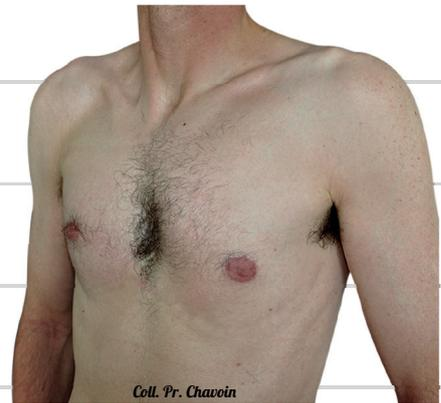

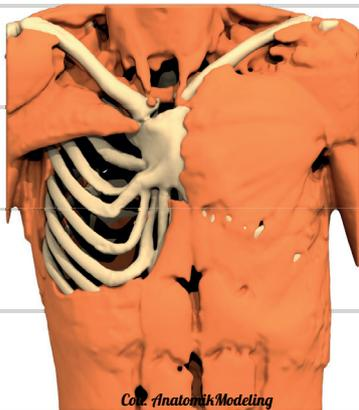

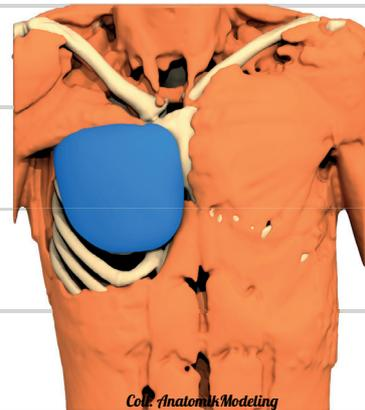

*Type : 4*

*Homme*

*Avant*

*3 mois après*

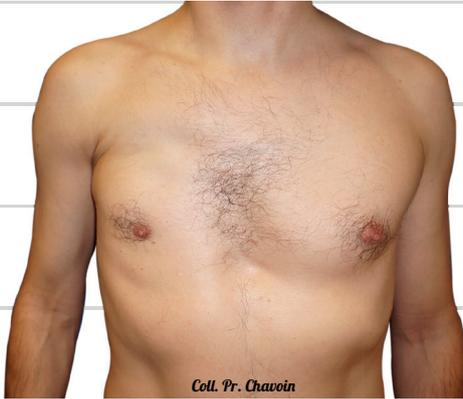

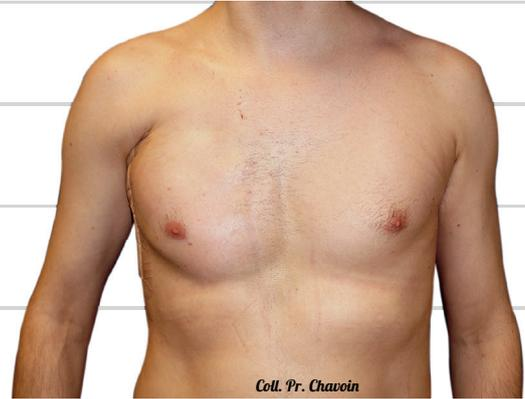

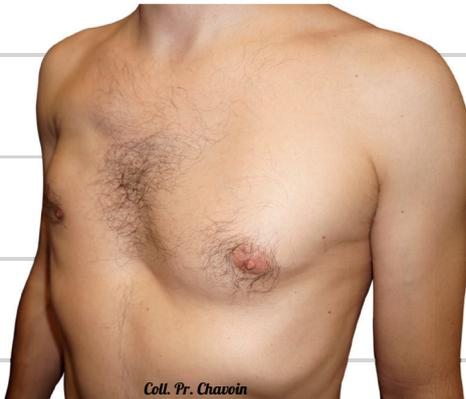

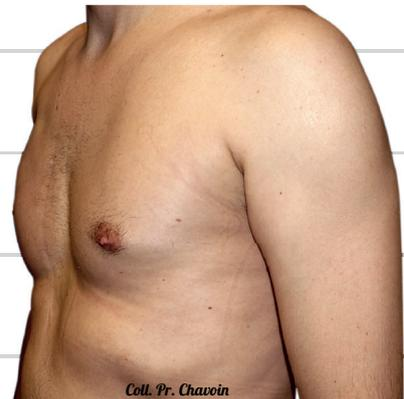

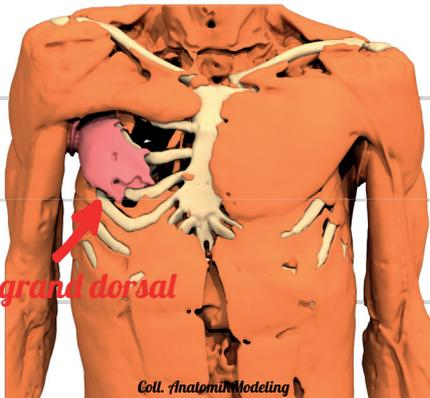

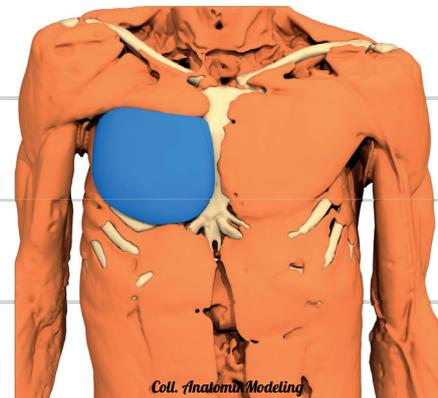

*Type : 1*

*Femme*

*Avant*

*3 mois après*

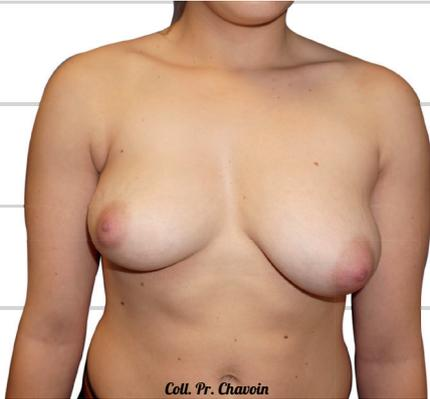

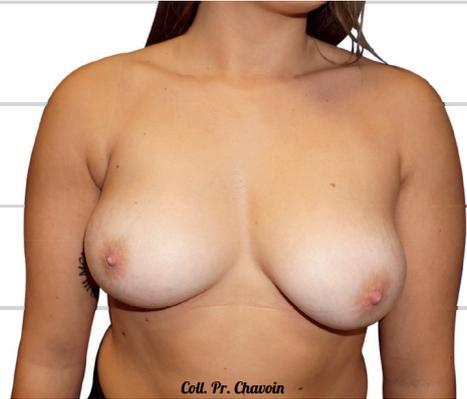

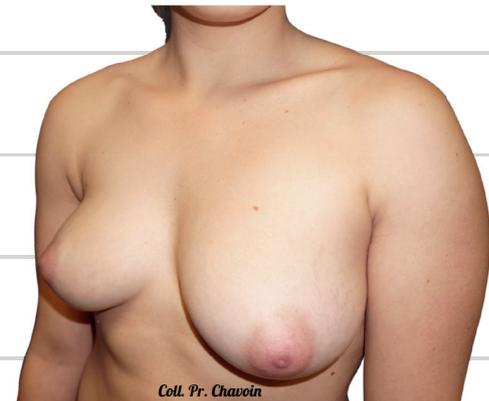

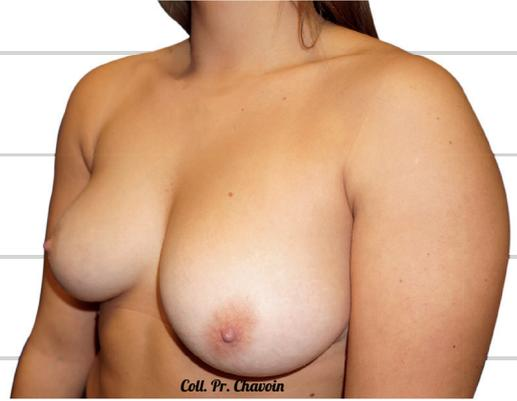

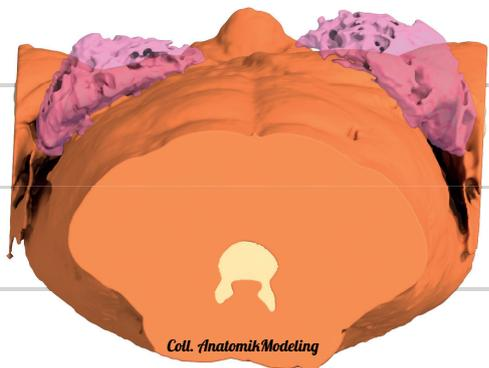

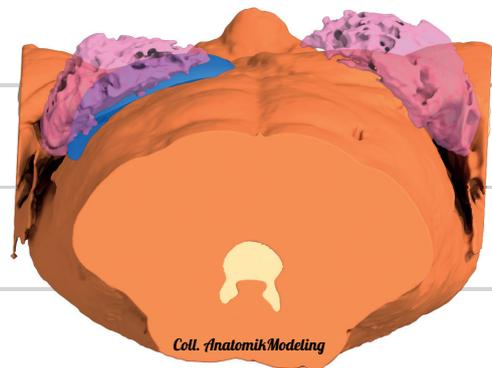

**Type : 2**

**Femme**

**Avant**

**1 an après**  
(avec implant mammaire gauche  
6 mois après l'opération)



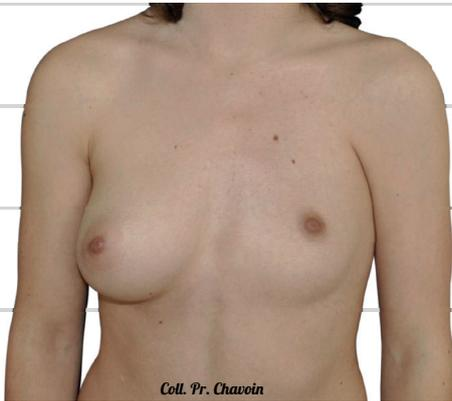

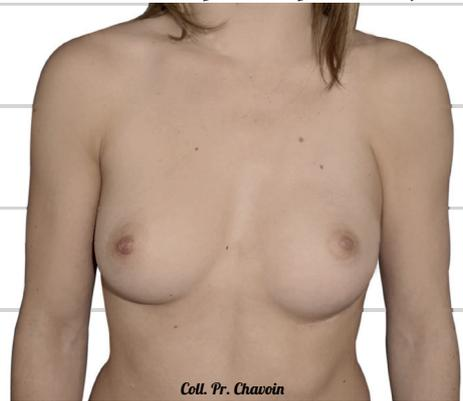

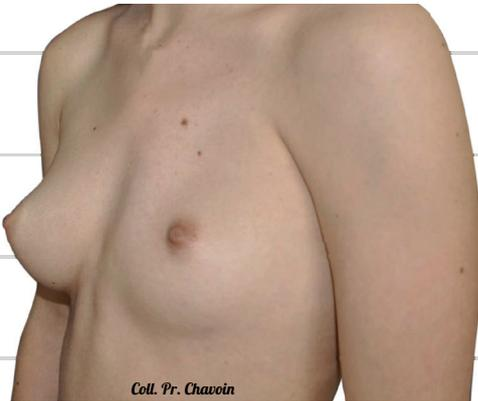

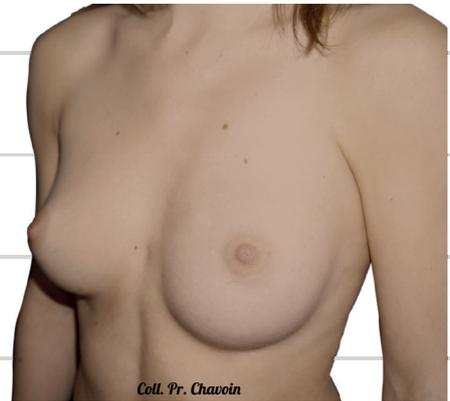

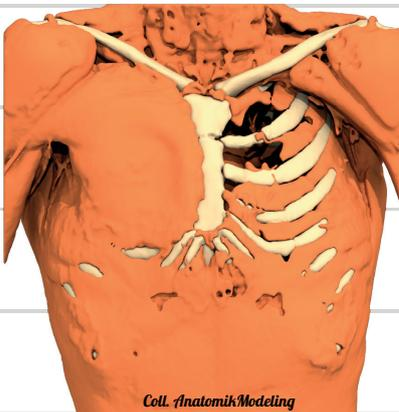

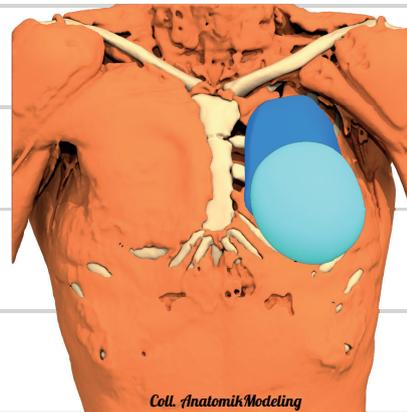

**Anatomik  
Modeling**

3D custom-made implants

**Type : 3**

**Femme**

**Avant**

**1 an après**  
(avec implant mammaire gauche  
6 mois après l'opération)



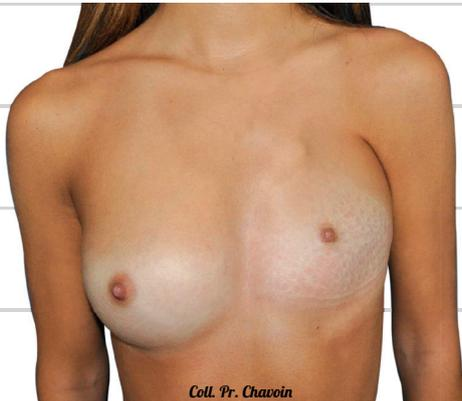

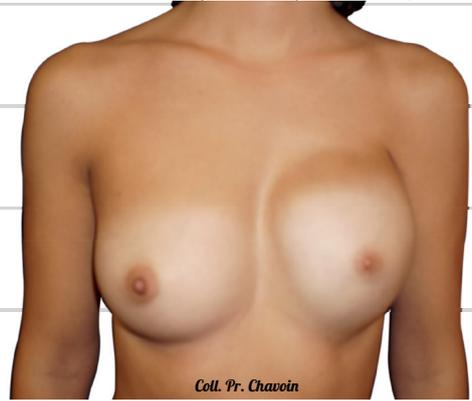

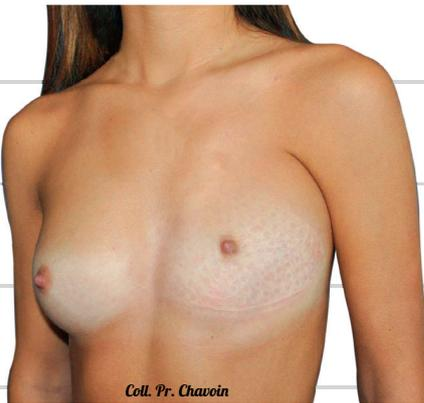

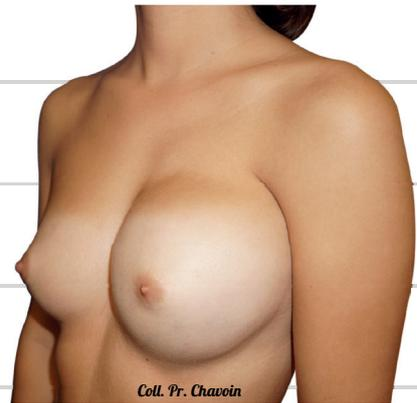

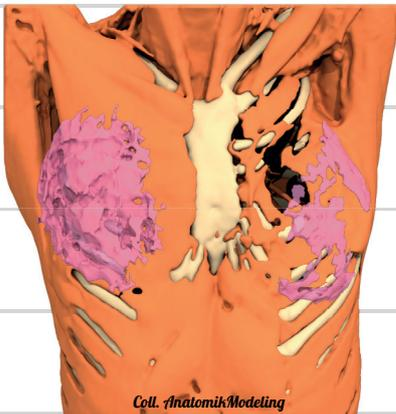

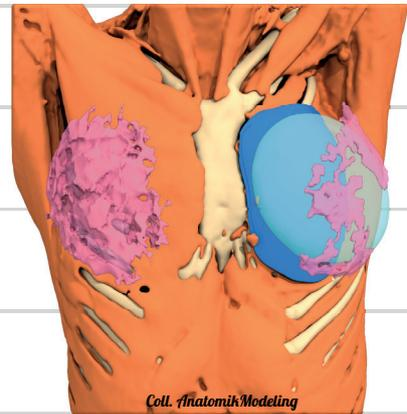

**Anatomik  
Modeling**

3D custom-made implants

**Type : 4**

**Femme**

**Avant**



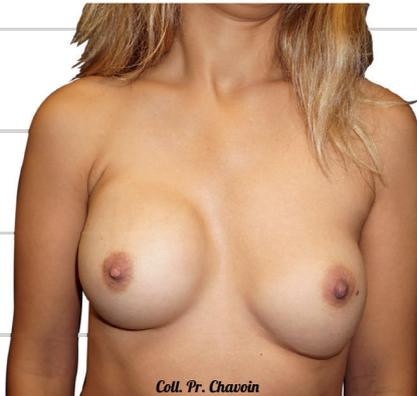

**1 an après**  
(avec implants mammaires  
6 mois après l'opération)



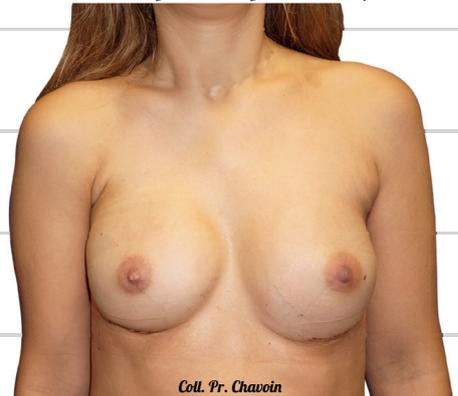

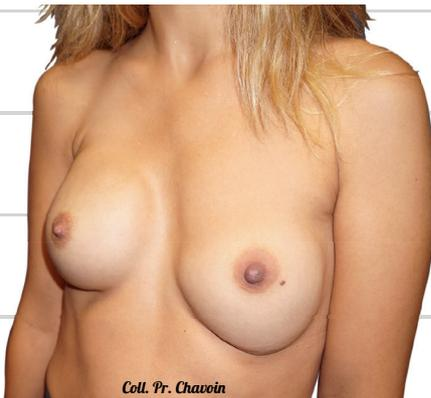

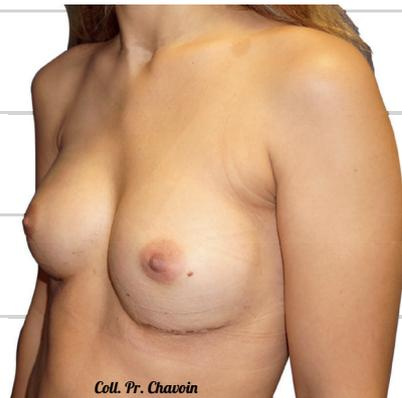

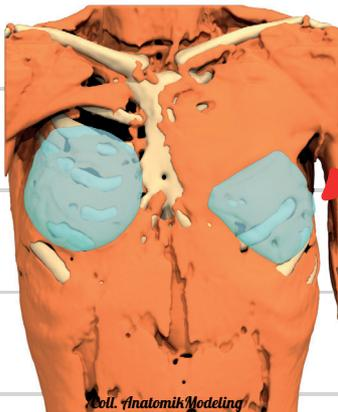

**Coque rétractile**



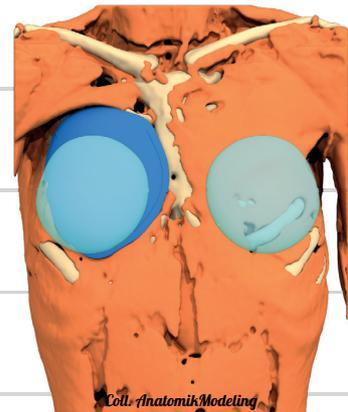

**Poland droit avec échecs  
implants mammaires bilatéraux**

**1er temps : Ablation prothèses mammaires  
et mise en place d'un implant thoracique 3D**  
**2ème temps : Nouvelles prothèses mammaires**